Samiur Rahim and Muhammad Manjurul Karim / Afr.J.Bio.Sc. 4(4) (2022) 116-126 https://doi.org/10.33472/AFJBS.4.4.2022.116-126

ISSN: 2663-2187



Lymphatic Filariasis: A systematic review on its morbidity and road to elimination

Samiur Rahim¹ and Muhammad Manjurul Karim^{2*}

¹Department of Microbiology, University of Dhaka, Dhaka 1000, Bangladesh. E-mail: samjur-28-2015817727@micro.du.ac.bd ²Department of Microbiology, University of Dhaka, Dhaka 1000, Bangladesh. E-mail: manjur@du.ac.bd

Abstract

Article Info

Volume 4, Issue 4, October 2022 Received : 04 April 2022 Accepted : 21 September 2022 Published : 05 October 2022 doi: 10.33472/AFJBS.4.4.2022.116-126

Lymphatic filariasis is caused by parasitic nematodes transmitted to humans by mosquito bites. It is endemic in tropical and subtropical countries where more than a billion people are at risk of being infected, and some 51 million people are clinically affected. Infective filarial larvae entering human through mosquito bites develops in to adult worm that damages the lymphatic system irreversibly. This lymphatic damage facilitates bacterial infection leading to lymphedema resulting in permanent disfigurement of limbs, and consequent increase in social burden and poverty. Diagnosis based on observing microfilaria in blood and tissue, or serology is widely used. Effective and affordable treatment and mass drug administration by World Health Organization (WHO) have dramatically reduced the incidence of filariasis in most of the endemic countries and many of which have eradicated this disease. This review highlights the epidemiology with emphasis on precision diagnosis, useful treatment and rehabilitation with a view to eliminating this Neglected Tropical Disease (NTD) worldwide by 2030 as planned by WHO.

Keywords: Lymphatic filariasis, Lymphedema, Mass drug administration, Neglected Tropical Disease (NTD), Diethylcarbamazine

© 2022 Samiur Rahim and Muhammad Manjurul Karim. This is an open access article under the CC BY license (https://creativecommons.org/licenses/by/4.0/), which permits unrestricted use, distribution, and reproduction in any medium, provided you give appropriate credit to the original author(s) and the source, provide a link to the Creative Commons license, and indicate if changes were made.

1. Introduction

Lymphatic filariasis (LF) is a vector borne disease caused by majorly three nematodes within family Onchocercidae including *Wuchereria bancrofti*, *Brugia malayi* and *Brugia timori*, which are transmitted by mosquitoes. According to World Health Organization (WHO), *W. bancrofti* is responsible for nearly 90% of LF infections worldwide. On the contrary, *B. malayi* is prevalent only in some parts of South and Southeast Asia, and *B. timori* is found only in Indonesia (World Health Organization, 2020). Disease is endemic in 72 countries with more than a billion people are at risk of infection and some 51 million people are clinically affected worldwide (World Health Organization, 2020).

LF is identified as a Neglected Tropical Disease (NTD) by WHO. Chronic symptoms of LF are disfiguring and burdensome, creating social liability and poverty. The epic body therefore set goals for its control and management by year 2030. Considering the Sustainable Development Goals (SDG) 2030 set by United Nations

^{*} Corresponding author: Muhammad Manjurul Karim, Department of Microbiology, University of Dhaka, Dhaka 1000, Bangladesh. E-mail: manjur@du.ac.bd

^{2663-2187/© 2022.} Samiur Rahim and Muhammad Manjurul Karim. This is an open access article distributed under the Creative Commons Attribution License, which permits unrestricted use, distribution, and reproduction in any medium, provided the original work is properly cited.

(UN), this review summarizes current status of filariasis worldwide, available diagnostic proceduresconventional and modern, recent advances in anti-filarial treatment including conventional practices and their pros and cons, and different control strategies with special emphasis on MDA citing the efforts taken by Bangladesh en route to its elimination.

2. Clinical manifestation

LF begins asymptomatically and develops to elephantiasis. Progression of asymptomatic LF to symptomatic LF is influenced by factors like host's immune response and cumulative acquisition of worms (Freedman *et al.*, 1994). Although more than half of filarial infections are asymptomatic, lymphatic abnormalities do develop. A study in India revealed abnormalities in lower limb lymphatics in 63.5% of 52 asymptomatic children (Kar *et al.*, 2017).

The most frequent acute clinical signs of LF are Acute Dermato-Lymphangio-Adenitis (ADLA), which are generally accompanied by fever, chills, headache, discomfort in affected region, and vomiting. In severe instances however, there may be toxemia, altered sensorium, and urine incontinence (Shenoy, 2008). ADLA attacks are linked to secondary infections by bacteria, such as group A streptococcus, which cause inflammations of lymph glands (lymphadenitis) and lymph channels (lymphangitis) as they gain access to lymphatics that have been affected and dysfunctional due to filarial infection, resulting in ADLA attacks and afterward lymphedema (Suma *et al.*, 1997). Skin lesions established by fungal infection in interdigital spaces, injuries or infections in foot facilitate passage of such bacteria into afflicted limbs (Shenoy *et al.*, 1995). Acute attacks become more frequent as disease progress and abet development of lymphedema (Shenoy *et al.*, 1998).

Human might develop hypersensitivity response known as tropical pulmonary eosinophilia (TPE) to filarial antigens of *W. bancrofti* and *B. malayi* (WEBB *et al.*, 1960) with low frequency (<0.5%) in endemic areas (*Lymphatic filariasis/: the disease and its control, fifth report of the WHO Expert Committee on Filariasis*, 1992). TPE is characterized by high eosinophilia levels (>3,000/ μ m and may rise as high as 80,000/ μ m), asthma-like symptoms and restrictive lung disease (Boggild *et al.*, 2004). Antigenic components released by degenerating microfilariae trapped in pulmonary microcirculation elicit an immunological response and eosinophil degranulation, resulting in a severe eosinophilic inflammation affecting lower airways (Nutman *et al.*, 1989; and Udwadia, 1975).

Hydrocele, a secondary disorder to LF, is a painless expansion of scrotum in adult males mostly caused by *W. bancrofti* (Debas *et al.*, 2015; and Norões and Dreyer, 2010). Migration of adult worm and their persistence in scrotal lymphatic system leads to clogging of lymphatic system and hydrocele. Acute hydroceles are caused by death of filarial worms, which typically occurs after medical treatment. Inflammatory response to dissolving worms causes a temporary lymphatic obstruction (Addiss and Brady, 2007; and Norões *et al.*, 2003). *W. bancrofti* is the most commonly associated filarial parasite with a chronic clinical presentation caused by a dysfunctional hydrocele lymph system as adult worms migrate to scrotal lymphatics and form scrotal nodules (Debas *et al.*, 2015; and Norões and Dreyer, 2010).

Lymphedema of limbs is a typical chronic symptom of LF that progresses to elephantiasis. In early stage, damage of limbs by lymphedema is reversible but skin thickens and folds in severe lymphedema, typically with hypertrichosis, black pigmentation, nodules, warty development, intertrigo in webs of toes, or chronic non-healing ulcers (Burri *et al.*, 1996).

3. Epidemiology

LF was endemic in 72 countries with an estimated case number of about 198 million people worldwide before Global Programme to Eliminate Lymphatic Filariasis (GPELF) in 2000 was in effect (Figure 1). On the 20th year, although GPELF could not achieve its original goal, 48 out of 72 endemic countries were considered to require MDA in the year 2020. While 8 countries stopped the MDA program, 17 countries eliminated LF resulting in the reduction of the disease burden by 74%, to an estimated 51 million globally (Mathew *et al.*, 2020; and *Weekly epidemiological record Relevé épidémiologique hebdomadaire*, 2021) (Figure 1). South East Asian region (SEAR) has the highest burden of LF, estimated more than 36 million cases, that accounts more than 70% of all global cases with around one million lymphedema patients and half a million of hydrocele patients in nine countries (Deshpande *et al.*, 2020). According to report of WHO on LF in 2020, although three out of nine endemic countries of SEAR are declared free of LF and one has stopped MDA program, near 500 million people required MDA in SEAR which is 58% of global MDA requirement (World Health Organization, 2020).

African region has the second highest number of LF cases in the world, having more than 10 million cases with 148,115 active lymphedema and around 137,696 hydrocele patients (Deshpande *et al.*, 2020). Currently, more than 339 million people of this region requires MDA. Notably, Equatorial Guinea and Gabon, 2 out of 36 endemic countries, however have not started any MDA program (*Weekly epidemiological record Relevé épidémiologique hebdomadaire*, 2021).

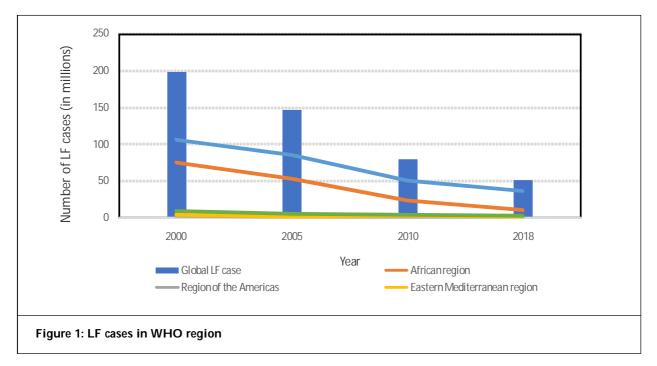

4. Diagnosis

Strategy of diagnosing and treating filarial infections varies depending on geographic location and availability to medical resources, and depends on a combination of clinical, radiographic, and laboratory diagnostic techniques ("CDC - Lymphatic Filariasis - Resources for Health Professionals," 2017; and Centers for Disease Control and Prevention, 2017a, 2017b). In endemic areas, objectives of early diagnosis are minimizing long-term illness consequences, monitoring, and treatment of infection. While diagnosing, it is important to establish patient's history of vector exposure because short periods of exposure, such as visiting an endemic area will not lead to high levels of microfilaria, as opposed to prolonged exposure, such as living in an endemic region. There are various techniques for diagnosing LF:

Microfilariae detection: Identification of microfilariae in peripheral blood on dyed thick and thin blood films has long been used to diagnose most filarial nematode infections. Considering microfilariae's periodicity, venous blood is collected when microfilaria levels are maximum, for example, a night time is preferred for *W. bancrofti* and *Brugia* spp, while day time is suitable for *Loa loa*, a filarial nematode that causes loasis (Mathison *et al.*, 2019; and Nanduri and Kazura, 1989). Capillary blood from periphery exams, which contain more microfilaria from *W. bancrofti* and *Brugia spp* than venous blood can be performed through finger pricks in addition to venous blood samples (Global Health, 2017; and Nanduri and Kazura, 1989). Microfilariae detection was extensively utilized in endemic regions across the world until development of immunological tests. Major disadvantages of this method are its periodic nature and the fact that it only works till lymphedema develops (Mendoza *et al.*, 2009).

Serologic Assays: An array of serological techniques targeting either antigen or antibodies is developed on field for diagnosis of LF including Enzyme Linked Immunosorbent Assay (ELISA), Luciferase Immuno Precipitation System (LIPS) and multiplex bead assay and Immune-Chromatographic Test (ICT) to avoid inconvenient night sampling.

Detection of antigen: First commercial *W. bancrofti* antigen test kit was based on monoclonal antibody Og4C3 (Trop-Ag *W. bancrofti* ELISA kit, JCU Tropical Biotechnology Pty Ltd, Queensland, Australia); it detects Circulatory Filarial Antigen (CFA) in ELISA (More and Copeman, 1990; and Weil *et al.*, 1997). This test results negative for patients of *Onchocerca volvulus* and *B. malayi* (Harnett *et al.*, 1999; and More and Copeman, 1990).

Although, this test can detect circulating antigen in 94–100% microfilaria carriers with high specificity, it is not used in regular diagnosis for its high cost (Harnett *et al.*, 1999; and Nicolas, 1997). On the contrary, a rapid ICT based assay, filariasis card test that uses mAb AD12.1 takes only 5–15 min to complete without any specialized equipment and gives comparable results to ELISA at low cost, hence is popularly used for diagnosis (Weil *et al.*, 1987, 1997). *B. malayi* has no antigen detection-based test used in routine diagnosis of LF (Harnett *et al.*, 1999). Multiple ELISA-based detection tests were developed to detect antigen of *O. volvulus* from blood and urine with specificities varying from 86% to 98%; as they corroborate high incidence of false positive, these methods are not used in regular diagnosis (Cabrera *et al.*, 1989; Mbacham *et al.*, 1992; and Schlie-Guzmán and Rivas-Alcalá, 1989).

Antibody detection: Antibody detection assays for LF was not well explored until development of ELISA and Radioimmunoassay (RIA) as they compensated for major drawback of most filarial antigen detection tests, the cross reactivity (Hamilton, 1985). Initially studied recombinant antigens from *B. malayi*, *W. bancrofti* had specificity issues (Dissanayake *et al.*, 1992; Harnett *et al.*, 1999; and Theodore *et al.*, 1993). An ELISA (CDC; Atlanta, GA) for IgG4 antibodies against recombinant Bm14 antigen has showed relatively high sensitivity (92%) and specificity (99%) in detection of *B. malayi* infection (Chandrashekar *et al.*, 1994; and Won *et al.*, 2018). Recently developed Wb123-based IgG and IgG4 LIPS assays can detect *W. bancrofti* infection with 100% sensitivity and 98% to 100% specificity (Kubofcik *et al.*, 2012; and Won *et al.*, 2018). Such detection assays can give accurate result in a relatively short time that makes them suitable for epidemiological surveys however, requirements of specialized equipment and trained personnel as well as high cost thwart its use in regular diagnosis.

X-ray and Ultrasound detection: Characteristic movement of living adult filarial worms of W. bancrofti, known as "filarial dance sign" in scrotal lymphatics is detected using ultrasonography having a 7.5 or 10 MHz probe(Arid, 2021; Panditi et al., 2016; and Singh et al., 2019). This method is suitable only for asymptomatic males with microfilaremia, and not useful once lymphedema develops (Freedman et al., 1994). B. malayi parasite can be detected in lymphatics of thigh, epitrochlear region, axilla, and popliteal fossa but not in scrotal lymphatics (Mendoza et al., 2009; and Shenoy et al., 2007). X-ray can identify calcified remains of the worms in the tissue, however its use is limited as it only detects dead adult worms (Mendoza et al., 2009).

Polymerase chain reaction (PCR) assay: PCR as well as Real Time PCR-based diagnosis of LF are available with primers mainly targeting multiple repeat sequences in chromosomal DNA (Dissanayake et al., 1991; Fischer et al., 1999; McCarthy et al., 1996; Rao et al., 2006; and Williams et al., 1988). These techniques can be applied for blood and urine, from where parasites can be detected and differentiated (Ximenes et al., 2014). A very sensitive and specific PCR detection method, based on a highly repeated DNA sequence of W. bancrofti (Sspl repeat) was developed in 1996 by Zhong et al (Nuchprayoon, 2009; and Zhong et al., 1996). However, it showed less sensitivity when compared to Og4C3 antigen-based ELISA assay in an epidemiological study in Thailand (Nuchprayoon et al., 2001). A semi-nested PCR that can detect as little as 0.001 fg of W. bancrofti DNA in blood sample produced 100% positive results on serum and urine samples collected from participants with positive in ICT card test (Kanjanavas et al., 2005; and Ximenes et al., 2014). Hha1 repeat based PCR assay can detect B. malayi infection with high sensitivity and specificity (Williams et al., 1988). Real Time PCR assays are available for both brugian and bancroftian filariasis (Nuchprayoon, 2009). Nuchprayoon et al developed an assay to differentiate filarial parasite at species level for W. bancrofti, B. malayi, B. pahangi, D. immitis, and D. repens making useful to diagnose and differentiate parasites in endemic areas with multiple causative agents and this assay consists of a PCR followed by RFLP analysis based on first internal transcribed spacer (ITS1) along with flanking 18S and 5.8S rDNA (Nuchprayoon et al., 2006; and Nuchprayoon et al., 2005).

5. Treatment

Lymphatic filariasis patients may present an asymptomatic infection. Acute and chronic manifestations and ADLA lead to elephantiasis which is incurable disfigurement of body parts specially limbs and genitals. Proper treatment of LF is necessary to prevent such complications and further spread of this illness. WHO recommended drugs include Diethylcarbamazine (DEC), Ivermectin, and Albendazole. These can be used for MDA programs too.

Diethylcarbamazine (DEC): DEC is effective in controlling all kinds of filarial parasites including *L. loa* and onchocerciasis (Mendoza *et al.*, 2009; and Tisch *et al.*, 2005). The recommended dose is 6 mg/ kg of body weight (Global Health, 2017; and Kazura *et al.*, 1993) which is effective for lowering microfilariae levels in blood, and

the impact lasts for a year. MDA of DEC has successfully reduced not only microfilarial infections, but also its prevalence more than 50% in South India (Yuvaraj *et al.*, 2008). Because of immune response to dying microfilariae, or lipopolysaccharide released from endosymbiotic *Wolbachia* spp, DEC usage may induce minor and self-limiting side effects such as fever, headache, myalgia, sore throat, or cough (Mendoza *et al.*, 2009). These reactions are more severe with onchocerciasis and loiasis which might require antipyretic or anti-inflammatory treatment.

Ivermectin (IVM): Ivermectin, a synthetic macrocyclic lactone molecule is used as a broad spectrum antiparasitic drug to treat a variety of parasitic diseases such as LF, onchocerciasis and loaiasis, as well as scabies, pediculosis, demodecidosis, and strongyloidiasis (Mendoza et al., 2009). A single dosage of IVM at 150–400 mg/kg body weight quickly reduces the amount of microfilaria in blood, for example, 90% of bancroftian filariasis (Cao et al., 1997; and Tisch et al., 2005). However, efficacy is temporary because IVM only kills microfilaria not adult worms, hence repeated course is necessary (Mendoza et al., 2009; and Tisch et al., 2005). Although in Cameroon, encephalopathy and neurologic decline were reported in only 1.83% of 50,929 patients after IVM treatment, in most cases side effects are mild and temporary (Mendoza et al., 2009; and Twum-Danso, 2003).

Albendazole (ALB): Albendazole is a broad-spectrum anthelmintic drug that only kills adult filarial worms. ALB is prescribed at doses of 400 mg twice daily for two weeks resulting in gradual decrease in microfilarial levels over the next six months (Gyapong *et al.*, 2005; and Tisch *et al.*, 2005).

Anti-wolbachial therapy: Wolbachia bacteria and filarial parasite have a symbiotic relationship. Use of antibiotics such as doxycycline against *Wolbachia* is a new strategy found effective against both bancroftian and brugian filariasis. Doses of doxycycline could be 200 mg/day in a 4-to-8-week course. A 4-week course in Ghana demonstrated 80% reduction of microfilariae of bancroftian filariasis patients (Debrah *et al.*, 2007). A randomized trial of doxycycline treatment for *B. malayi*-mediated LF in Indonesia yielded 98% reduction of *Wolbachia* loads after four months, and a microfilaremia reduction up to 87% after one year (Supali *et al.*, 2008).

Combination therapy: Drug combinations are increasingly being used for treating LF in endemic areas. A single dosage of DEC in conjunction with either ALB or IVM was found more effective than DEC alone. In a randomized community-based trial in Papua New Guinea, reduction up to 91.1% in microfilarial intensity was evidenced in a combination therapy than with DEC alone that reduced 57.5% cases (Bockarie et al., 1998). Furthermore, yearly transmission potential fell from 75.7 to 98.8% in areas receiving combination treatment, compared to 75.6 to 79.4% in those receiving DEC alone (Bockarie *et al.*, 1998). A single ALB dose plus IVM has the most sustained effect on microfilaremia (Ismail *et al.*, 1998). This combination effectively reduced microfilarial prevalence to 87.8% of the baseline at 7–12 months post-treatment (Beach *et al.*, 1999). Combination of DEC and ALB appears to have the highest macrofilaricidal impact (Ismail *et al.*, 1998). Doxycycline, in combination with DEC and ALB has also been proven effective in decreasing microfilaremia (Supali *et al.*, 2008; and Turner *et al.*, 2006).

Management and surgical treatment of lymphedema: Lymphedema is an irreversible condition for which there is no known treatment. In the early stages of lymphedema characterized by occasional swelling and acute attacks of lymphangitis, treatment with anti-filarial drugs was shown just prophylactic for patients (Dreyer *et al.*, 2001). As skin-folding develops, patient requires additional treatment to prevent ADLAs which was mostly related to secondary bacterial infection (Suma *et al.*, 1997). Proper hygiene of the infected areas is important to prevent ADLAs, that can be accomplished by washing the affected area with soap and water twice a day; keeping the area dry; clipping nails; and trying to prevent or promptly treat any local injuries or infections (Ciocon *et al.*, 1995; Dreyer *et al.*, 2001; and Palumbo, 2008). Resting legs at elevated position, use of an elastocrepe bandage, or tailor-made stockings, exercise, massage of affected limb and heat treatment can provide relief and may prevent further swelling progression (Chang *et al.*, 1989; Dreyer *et al.*, 2001; and Palumbo, 2008).

Surgery for lymphoedema of limb can be classified into two main types: bypass procedures and debulking operations (Tiwari *et al.*, 2002). Although men showed less improvement than women after debulking operations, overall, bypass procedures have showed promising outcome (Miller *et al.*, 1998; and Tiwari *et al.*, 2003).

6. MDA en route to LF Elimination

LF is an NTD that affects a large number of people in impoverished community. Chronic symptoms of LF are disfiguring and burdensome, accounting for an estimated 5.25 million disability-adjusted life-years (DALYs)

and at least US\$ 5.7 bn in yearly economic loss (Mathew *et al.*, 2020). International Task Force for Disease Eradication (ITFDE) listed LF as one of six infectious illnesses designated as "eradicable" or "possibly eradicable". GPELF was formed with two goals in mind: limit spread of LF by MDA and relieve suffering of afflicted patients through morbidity management and disability prevention.

On the 20th year, although GPELF could not achieve the set goals, it could able to eliminate LF in 17 countries, stop MDA program in eight countries while 48 countries continued its operation out of 73 endemic countries by the year 2020 with 86.3% of implementation units (IU) achieving effective coverage globally (*Weekly epidemiological record Relevé épidémiologique hebdomadaire*, 2021). Since 2000, more than 8.6 billion treatments were administered to over 925 million individuals worldwide (*Weekly epidemiological record Relevé épidémiologique hebdomadaire*, 2021) resulting in the reduction of incidence by 74%, to an estimated 51 million (Mathew *et al.*, 2020). 649.1 million persons were out of MDA, representing a 43% reduction from the total population living in IUs that were considered endemic, indicating continued progress in effect towards achieving SDG goal 3.3 (World Health Organization, 2020). Population receiving MDA in 2020 was 863.2 million, with 358.8 million persons treated (41.6%), a 34% decrease from 2019 owing to COVID-19 pandemic (*Weekly epidemiological record Relevé épidémiologique hebdomadaire*, 2021; and World Health Organization, 2020).

South East Asian region (SEAR) has the largest LF burden, with just India accounting for more than half of the world LF burden in 2020 (Figure 2) (Kapa and Mohamed, 2021; and *Weekly epidemiological record Relevé épidémiologique hebdomadaire*, 2021). SEAR nations formed National Programs to Eliminate LF (NPELF), with 2020 as target date. By 2020, 91.8% of IUs achieved effective coverage and three countries including Maldives, Thailand and Sri Lanka were declared free of LF and Bangladesh been under post MDA surveillance (Figure 2).

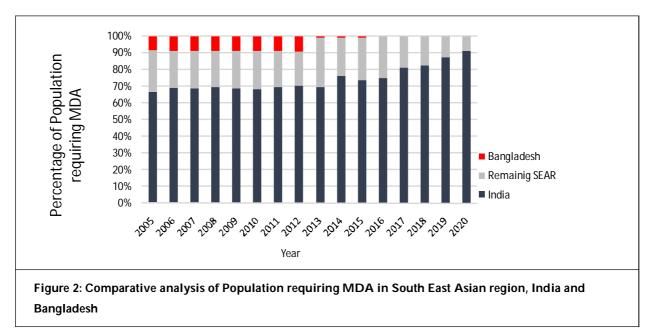

Bangladesh strategy for eliminating LF: Bangladesh was formerly one of the countries having the largest number of LF victims. Despite being a low- to middle-income country, Bangladesh shines out in SEAR due to the best practices implemented by the NPELF. Filariasis Elimination Program was launched on 9th November, 2001 with implementation of the first MDA (Khanum *et al.*, 2013). Each of 19 endemic districts was designated as an IU for MDA targeting around 35 million people. By 2010, LF program effectively gave at least three rounds of MDA to each of the 19 endemic districts, with 12 districts getting more than six rounds of MDA, totaling more than 150 million doses to the target population (Hafiz *et al.*, 2015; and Shamsuzzaman *et al.*, 2017). Transmission Assessment Surveys (TAS) 1 was implemented in five districts in 2011, and by 2016 all endemic districts were under TAS1, and MDA program in all IUs was terminated following satisfactory achievement (Shamsuzzaman *et al.*, 2017; and *WeekIy epidemiological record Relevé épidémiologique hebdomadaire*, 2021). Second round of TAS (TAS2) was implemented from 2013 to 2018 (Kapa and Mohamed, 2021). Its third round (TAS3), scheduled to be completed by 2020 was interrupted due to COVID-19 pandemic, however survey duration was extended to 2021 (WeekIy epidemiological record Relevé épidémiologique hebdomadaire, 2021).

7. Conclusion

Despite the fact that, GPELF's 2020 aim was not met, the globe has made remarkable progress toward LF eradication and has already lowered disease burden dramatically. Both MDA and TAS were halted due to Covid-19 pandemic that specifically postponed 167 surveys in SEAR alone until 2021. Despite a catastrophic global pandemic, progress was achieved throughout GPELF in 2020, and in order to meet NTD road plan objectives for 2030, WHO is pushing countries to continue MDA and TAS utilizing enhanced MDA delivery systems, as well as extend access to necessary treatment for lymphedema patients.

References

- Addiss, D.G., and Brady, M.A. (2007). Morbidity management in the Global Programme to Eliminate Lymphatic Filariasis: A review of the scientific literature. *Filaria Journal*, *6*, 1–19. https://doi.org/10.1186/1475-2883-6-2
- Arid, M.K. (2021). Scrotal Filariasis, the Importance of Filarial Dance Sign in Scrotal Ultrasound. *Open Journal* of Medical Imaging, 11(01), 1–5. https://doi.org/10.4236/ojmi.2021.111001
- Beach, M.J., Streit, T.G., Addiss, D.G., Prospere, R., Roberts, J.M. and Lammie, P.J. (1999). Assessment of combined ivermectin and albendazole for treatment of intestinal helminth and Wuchereria bancrofti infections in Haitian schoolchildren. *The American Journal of Tropical Medicine and Hygiene*, 60(3), 479–486. https://doi.org/10.4269/ajtmh.1999.60.479
- Bockarie, M.J., Alexander, N.D.E., Hyun, P., Dimber, Z., Bockarie, F., Ibam, E., ... Kazura, J.W. (1998). Randomised community-based trial of annual single-dose diethylcarbamazine with or without ivermectin against Wuchereria bancrofti infection in human beings and mosquitoes. *Lancet*, 351(9097), 162–168. https://doi.org/10.1016/S0140-6736(97)07081-5
- Boggild, A.K., Keystone, J.S. and Kain, K.C. (2004). Tropical pulmonary eosinophilia: A case series in a setting of nonendemicity. *Clinical Infectious Diseases*, 39(8), 1123–1128. https://doi.org/10.1086/423964
- Burri, H., Loutan, L., Kumaraswami, V. and Vijayasekaran, V. (1996). Skin changes in chronic lymphatic filariasis. *Transactions of the Royal Society of Tropical Medicine and Hygiene*, *90*(6), 671–674. https://doi.org/ 10.1016/s0035-9203(96)90428-9
- Cabrera, Z., Parkhouse, R.M., Forsyth, K., Gomez Priego, A., Pabon, R. and Yarzabal, L. (1989). Specific detection of human antibodies to Onchocerca volvulus. *Tropical Medicine and Parasitology/: Official Organ of Deutsche Tropenmedizinische Gesellschaft and of Deutsche Gesellschaft Fur Technische Zusammenarbeit (GTZ)*, 40(4), 454–459.
- Cao, W.C., Van Der Ploeg, C.P.B., Plaisier, A.P., Sivera Van Der Sluijs, I.J. and Habbema, J.D.F. (1997). Ivermectin for the chemotherapy of bancroftian filariasis: A meta- analysis of the effect of single treatment. *Tropical Medicine and International Health*, 2(4), 393–403. https://doi.org/10.1111/j.1365-3156.1997.tb00157.x
- CDC Lymphatic Filariasis Resources for Health Professionals. (2017).
- Centers for Disease Control and Prevention. (2017a). CDC Loiasis Resources for Health Professionals. Loiasis. Retrieved from https://www.cdc.gov/parasites/loiasis/health_professionals/index.html
- Centers for Disease Control and Prevention. (2017b). CDC Onchocerciasis Resources for Health Professionals. Parasites - Onchocerciasis (Also Known as River Blindness).
- Chandrashekar, R., Curtis, K.C., Ramzy, R.M., Liftis, F., Li, B.W. and Weil, G.J. (1994). Molecular cloning of Brugia malayi antigens for diagnosis of lymphatic filariasis. *Molecular and Biochemical Parasitology*, 64(2), 261–271. https://doi.org/10.1016/0166-6851(94)00035-2
- Chang, T.S., Han, L.Y., Gan, J.L. and Huang, W.Y. (1989). Microwave: an alternative to electric heating in the treatment of peripheral lymphedema. *Lymphology*, 22(1), 20-24. Retrieved from http://europepmc.org/abstract/MED/2725053
- Ciocon, J.O., Galindo-Ciocon, D. and Galindo, D. J. (1995). Raised Leg Exercises for Leg Edema in the Elderly. Angiology, 46(1), 19–25. https://doi.org/10.1177/000331979504600103
- Debas, H.T., Donkor, P., Gawande, A., Jamison, D.T., Kruk, M.E. and Mock, C.N. (Eds.). (2015). *Essential Surgery:* Disease Control Priorities, Third Edition (Volume 1). https://doi.org/10.1596/978-1-4648-0346-8

- Debrah, A.Y., Mand, S., Marfo-Debrekyei, Y., Batsa, L., Pfarr, K., Buttner, M., ... Hoerauf, A. (2007). Macrofilaricidal effect of 4 weeks of treatment with doxycycline on Wuchereria bancrofti. *Tropical Medicine and International Health*, 12(12), 1433–1441. https://doi.org/10.1111/j.1365-3156.2007.01949.x
- Deshpande, A., Miller-Petrie, M.K., Lindstedt, P.A., Baumann, M.M., Johnson, K.B., Blacker, B.F., ... Reiner, R.C. (2020). The global distribution of lymphatic filariasis, 2000–18: a geospatial analysis. *The Lancet Global Health*, 8(9), e1186–e1194. https://doi.org/10.1016/S2214-109X(20)30286-2
- Dissanayake, S., Min, X., and Piessens, W.F. (1991). Detection of amplified Wuchereria bancrofti DNA in mosquitoes with a nonradioactive probe. *Molecular and Biochemical Parasitology*, 45(1), 49–56. https://doi.org/10.1016/0166-6851(91)90026-3
- Dissanayake, S., Xu, M. and Piessens, W. F. (1992). A cloned antigen for serological diagnosis of Wuchereria bancrofti microfilaremia with daytime blood samples. *Molecular and Biochemical Parasitology*, 56(2), 269–277. https://doi.org/10.1016/0166-6851(92)90176-K
- Dreyer, G., Addiss, D., Bettinger, J., Dreyer, P., Norões, J. and Rio, F. (2001). Lymphoedema Staff Manual: Treatment and Prevention of Problems Associated with Lymphatic Filariasis. *World Health Organization*.
- Fischer, P., Liu, X., Lizotte-Waniewski, M., Kamal, I.H., Ramzy, R.M.R. and Williams, S.A. (1999). Development of a quantitative, competitive polymerase chain reaction-enzyme-linked immunosorbent assay for the detection of Wuchereria bancrofti DNA. *Parasitology Research*, 85(3), 176–183. https://doi.org/10.1007/ s004360050531
- Freedman, D.O., de Almeida Filho, P.J., Besh, S., Maia e Silva, M.C., Braga, C., and Maciel, A. (1994). Lymphoscintigraphic analysis of lymphatic abnormalities in symptomatic and asymptomatic human filariasis. *The Journal of Infectious Diseases*, 170(4), 927–933. https://doi.org/10.1093/infdis/170.4.927
- Global Health. (2017). CDC DPDx Lymphatic Filariasis. *December 14*. Retrieved from https://www.cdc.gov/ dpdx/lymphaticfilariasis/index.html
- Gyapong, J.O., Kumaraswami, V., Biswas, G. and Ottesen, E.A. (2005). Treatment strategies underpinning the global programme to eliminate lymphatic filariasis. *Expert Opinion on Pharmacotherapy*, 6(2), 179–200. https://doi.org/10.1517/14656566.6.2.179
- Hafiz, I., Graves, P., Haq, R., Flora, M.S., and Kelly-Hope, L.A. (2015). Clinical case estimates of lymphatic filariasis in an endemic district of Bangladesh after a decade of mass drug administration. *Transactions of the Royal Society of Tropical Medicine and Hygiene*, 109(11), 700–709. https://doi.org/10.1093/trstmh/trv084
- Hamilton, R.G. (1985). Application of immunoassay methods in the serodiagnosis of human filariasis. *Reviews* of Infectious Diseases, 7(6), 837–843. https://doi.org/10.1093/clinids/7.6.837
- Harnett, W., Bradley, J.E. and Garate, T. (1999). Molecular and immunodiagnosis of human filarial nematode infections. *Parasitology*, 117(7), S59. https://doi.org/10.1017/s0031182099004084
- Ismail, M.M., Jayakody, R.L., Weil, G.J., Nirmalan, N., Jayasinghe, K.S.A., Abeyewickrema, W., ... Dissanaike, A.S. (1998). Efficacy of single dose combinations of albendazole, ivermectin and diethylcarbamazine for the treatment of bancroftian filariasis. *Transactions of the Royal Society of Tropical Medicine and Hygiene*, 92(1), 94–97. https://doi.org/10.1016/S0035-9203(98)90972-5
- Kanjanavas, P., Tan-Ariya, P., Khawsak, P., Pakpitcharoen, A., Phantana, S., and Chansiri, K. (2005). Detection of lymphatic Wuchereria bancrofti in carriers and long-term storage blood samples using semi-nested PCR. *Molecular and Cellular Probes*, 19(3), 169–172. https://doi.org/10.1016/j.mcp.2004.11.003
- Kapa, D.R. and Mohamed, A.J. (2021). Progress and impact of 20 years of a lymphatic filariasis elimination programme in South-East Asia. *International Health*, 13, S17–S21. https://doi.org/10.1093/inthealth/ihaa056
- Kar, S.K., Dwibedi, B., Das, B.K., Agrawala, B.K., Ramachandran, C.P. and Horton, J. (2017). Lymphatic pathology in asymptomatic and symptomatic children with Wuchereria bancrofti infection in children from Odisha, India and its reversal with DEC and albendazole treatment. *PLoS Neglected Tropical Diseases*, 11(10), 1– 19. https://doi.org/10.1371/journal.pntd.0005631
- Kazura, J., Greenberg, J., Perry, R., Weil, G., Day, K. and Alpers, M. (1993). Comparison of Single-Dose Diethylcarbamazine and Ivermectin for Treatment of Bancroftian Filariasis in Papua New Guinea. *The*

American Journal of Tropical Medicine and Hygiene, 49(6), 804–811. https://doi.org/10.4269/ ajtmh.1993.49.804

- Khanum, H., Nath, R., Musa, S., Farhana Zaman, R. and Hossain, M. (2013). Lymphatic Filariasis in Northern Part of Bangladesh. *Univ. j. Zool. Rajshahi. Univ*, 32, 59–65. Retrieved from http://journals.sfu.ca/bd/ index.php/UJZRU
- Kubofcik, J., Fink, D. L. and Nutman, T. B. (2012). Identification of Wb123 as an Early and Specific Marker of Wuchereria bancrofti Infection. *PLoS Neglected Tropical Diseases*, 6(12). https://doi.org/10.1371/ journal.pntd.0001930
- Lymphatic filariasis/: the disease and its control, fifth report of the WHO Expert Committee on Filariasis. (1992). Retrieved from https://apps.who.int/iris/handle/10665/39309
- Mathew, C.G., Bettis, A.A., Chu, B.K., English, M., Ottesen, E.A., Bradley, M.H. and Turner, H.C. (2020). The health and economic burdens of lymphatic filariasis prior to mass drug administration programs. *Clinical Infectious Diseases*, 70(12), 2561–2567. https://doi.org/10.1093/cid/ciz671
- Mathison, B.A., Couturier, M.R. and Pritt, B.S. (2019). Diagnostic identification and differentiation of microfilariae. *Journal of Clinical Microbiology*, 57(10), 1–13. https://doi.org/10.1128/JCM.00706-19
- Mbacham, W.F., Titanji, V.P., Thunberg, L., Holmdahl, R. and Rubin, K. (1992). A monoclonal antibody-based immunodiagnostic assay for onchocerciasis. *Tropical Medicine and Parasitology/: Official Organ of Deutsche Tropenmedizinische Gesellschaft and of Deutsche Gesellschaft Fur Technische Zusammenarbeit (GTZ)*, 43(2), 83–90.
- McCarthy, J.S., Zhong, M., Gopinath, R., Ottesen, E.A., Williams, S.A., and Nutman, T. B. (1996). Evaluation of a polymerase chain reaction-based assay for diagnosis of Wuchereria bancrofti infection. *Journal of Infectious Diseases*, 173(6), 1510–1514. https://doi.org/10.1093/infdis/173.6.1510

Mendoza, N., Li, A., Gill, A., and Tyring, S. (2009). Filariasis/: diagnosis. Dermatologic Therapy, 22, 475–490.

- Miller, T.A., Wyatt, L.E. and Rudkin, G.H. (1998). Staged Skin and Subcutaneous Excision for Lymphedema: A Favorable Report of Long-Term Results. *Plastic and Reconstructive Surgery*, *102*(5). Retrieved from https://journals.lww.com/plasreconsurg/Fulltext/1998/10000/Staged_Skin_and_Subcutaneous_Excision_for.22.aspx
- More, S.J. and Copeman, D.B. (1990). A highly specific and sensitive monoclonal antibody-based ELISA for the detection of circulating antigen in bancroftian filariasis. *Tropical Medicine and Parasitology/: Official Organ of Deutsche Tropenmedizinische Gesellschaft and of Deutsche Gesellschaft Fur Technische Zusammenarbeit (GTZ)*, 41(4), 403–406.
- Nanduri, J. and Kazura, J.W. (1989). Clinical and Laboratory Aspects of Filariasis. *CLINICAL MICROBIOLOGY REVIEWS*, 2(1), 64–71. https://doi.org/10.1055/s-2007-1016343
- Nicolas, L. (1997). New tools for diagnosis and monitoring of bancroftian filariasis parasitism: The Polynesian experience. *Parasitology Today*, 13(10), 370–375. https://doi.org/10.1016/S0169-4758(97)01125-3
- Noroes, J., Addiss, D., Cedenho, A., Figueredo-Silva, J., Lima, G., and Dreyer, G. (2003). Pathogenesis of filarial hydrocele: risk associated with intrascrotal nodules caused by death of adult Wuchereria bancrofti. *Transactions of the Royal Society of Tropical Medicine and Hygiene*, 97(5), 561–566. https://doi.org/10.1016/ s0035-9203(03)80029-9
- Norões, J., and Dreyer, G. (2010). A mechanism for chronic filarial hydrocele with implications for its surgical repair. *PLoS Neglected Tropical Diseases*, 4(6). https://doi.org/10.1371/journal.pntd.0000695
- Nuchprayoon, S, Yentakam, S., Sangprakarn, S., and Junpee, A. (2001). Endemic bancroftian filariasis in Thailand: detection by Og4C3 antigen capture ELISA and the polymerase chain reaction. *Journal of the Medical Association of Thailand = Chotmaihet Thangphaet*, 84(9), 1300–1307.
- Nuchprayoon, Surang. (2009). Review: DNA-based diagnosis of lymphatic filariasis. Southeast Asian Journal of Tropical Medicine and Public Health, 40(5), 604–613.
- Nuchprayoon, Surang, Junpee, A., Nithiuthai, S., Chungpivat, S., Suvannadabba, S., and Poovorawan, Y. (2006). Detection of filarial parasites in domestic cats by PCR-RFLP of ITS1. *Veterinary Parasitology*, 140(3–4), 366–372. https://doi.org/10.1016/j.vetpar.2006.04.003

- Nuchprayoon, Surang, Junpee, A., Poovorawan, Y., and Scott, A. L. (2005). Detection and differentiation of filarial parasites by universal primers and polymerase chain reaction-restriction fragment length polymorphism analysis. *The American Journal of Tropical Medicine and Hygiene*, 73(5), 895–900.
- Nutman, T.B., Vijayan, V.K., Pinkston, P., Kumaraswami, V., Steel, C., Crystal, R.G., and Ottesen, E.A. (1989). Tropical pulmonary eosinophilia: analysis of antifilarial antibody localized to the lung. *The Journal of Infectious Diseases*, 160(6), 1042–1050. https://doi.org/10.1093/infdis/160.6.1042
- Palumbo, E. (2008). Filariasis: diagnosis, treatment and prevention. *Acta Bio-Medica/: Atenei Parmensis*, 79(2), 106–109.
- Panditi, S., Shelke, A.G. and Thummalakunta, L.N.P. (2016). "Filarial dance sign" real-time ultrasound diagnosis of filarial ophoritis. *Journal of Clinical Ultrasound*, 44(8), 500–501. https://doi.org/10.1002/jcu.22359
- Rao, R.U., Weil, G.J., Fischer, K., Supali, T. and Fischer, P. (2006). Detection of Brugia parasite DNA in human blood by real-time PCR. *Journal of Clinical Microbiology*, 44(11), 3887–3893. https://doi.org/10.1128/ JCM.00969-06
- Schlie-Guzmán, M.A., and Rivas-Alcalá, A.R. (1989). Antigen detection in onchocerciasis: correlation with worm burden. Tropical Medicine and Parasitology/: Official Organ of Deutsche Tropenmedizinische Gesellschaft and of Deutsche Gesellschaft Fur Technische Zusammenarbeit (GTZ), 40(1), 47–50.
- Shamsuzzaman, A.K.M., Haq, R., Karim, M.J., Azad, M.B., Mahmood, A.S.M.S., Khair, A., Rahman, M.M., Hafiz, I., Ramaiah, K.D., Mackenzie, C.D., Mableson, H.E. and Kelly-Hope, L.A. (2017). The significant scale up and success of Transmission Assessment Surveys "TAS" for endgame surveillance of lymphatic filariasis in Bangladesh: One step closer to the elimination goal of 2020. *PLoS Neglected Tropical Diseases*, 11(1), 1–19. https://doi.org/10.1371/journal.pntd.0005340
- Shenoy, R.K. (2008). Clinical and pathological aspects of filarial lymphedema and its management. *Korean Journal of Parasitology*, 46(3), 119–125. https://doi.org/10.3347/kjp.2008.46.3.119
- Shenoy, R.K., Sandhya, K., Suma, T.K. and Kumaraswami, V. (1995). A preliminary study of filariasis related acute adenolymphangitis with special reference to precipitating factors and treatment modalities. *The Southeast Asian Journal of Tropical Medicine and Public Health*, 26, 301–305.
- Shenoy, R.K., Suma, T.K., Kumaraswami, V., Padma, S., Rahmah, N., Abhilash, G. and Ramesh, C. (2007). Doppler ultrasonography reveals adult-worm nests in the lymph vessels of children with brugian filariasis. Annals of Tropical Medicine and Parasitology, 101(2), 173–180. https://doi.org/10.1179/ 136485907X154566
- Shenoy, R.K., Suma, T.K., Rajan, K. and Kumaraswami, V. (1998). Prevention of acute adenolymphangitis in brugian filariasis: comparison of the efficacy of ivermectin and diethylcarbamazine, each combined with local treatment of the affected limb. Annals of Tropical Medicine and Parasitology, 92(5), 587–594. https://doi.org/10.1080/00034989859285
- Singh, T., Sandhu, G. and Singla, V. (2019). Filarial dance sign in breast lump. *BMJ Case Reports*, 12(4), 1–2. https://doi.org/10.1136/bcr-2019-229956
- Suma, T.K., Shenoy, R.K., Varghese, J., Kuttikkal, V.V. and Kumaraswami, V. (1997). Estimation of ASO titer as an indicator of streptococcal infection precipitating acute adenolymphangitis in brugian lymphatic filariasis. *The Southeast Asian Journal of Tropical Medicine and Public Health*, 28(4), 826–830.
- Supali, T., Djuardi, Y., Pfarr, K.M., Wibowo, H., Taylor, M.J., Hoerauf, A., Houwing-Duistermaat, J.J., Yazdanbakhsh, M. and Sartono, E. (2008). Doxycycline treatment of Brugia malayi-infected persons reduces microfilaremia and adverse reactions after diethylcarbamazine and albendazole treatment. *Clinical Infectious Diseases*, 46(9), 1385–1393. https://doi.org/10.1086/586753
- Theodore, J.G., Kaliraj, P., Jayachandran, S. and Jayaraman, K. (1993). Cloning, over-expression and evaluation of a recombinant fusion protein of Wuchereria bancrofti towards its application as a diagnostic agent for bancroftian filariasis. *Parasitology*, 106 (Pt 4, 413–420. https://doi.org/10.1017/s0031182000067160
- Tisch, D.J., Michael, E. and Kazura, J.W. (2005). Mass chemotherapy options to control lymphatic filariasis: A systematic review. *Lancet Infectious Diseases*, 5(8), 514–523. https://doi.org/10.1016/S1473-3099(05)70192-4

Tiwari, A, Hamilton, G. and Myint, F. (2002). Management of lower limb lymphoedema. TFM Publishing Ltd.

- Tiwari, Alok, Cheng, K.S., Button, M., Myint, F. and Hamilton, G. (2003). Differential diagnosis, investigation, and current treatment of lower limb lymphedema. *Archives of Surgery*, 138(2), 152–161. https://doi.org/10.1001/archsurg.138.2.152
- Turner, J.D., Mand, S., Debrah, A.Y., Muehlfeld, J., Pfarr, K., McGarry, H.F., Adjei, O., Taylor, M.J. and Hoerauf, A. (2006). A randomized, double-blind clinical trial of a 3-week course of doxycycline plus albendazole and ivermectin for the treatment of Wuchereria bancrofti infection. *Clinical Infectious Diseases*: An Official Publication of the Infectious Diseases Society of America, 42(8), 1081–1089. https://doi.org/10.1086/501351
- Twum-Danso, N.A. (2003). Loa loa encephalopathy temporally related to ivermectin administration reported from onchocerciasis mass treatment programs from 1989 to 2001: implications for the future. *Filaria Journal*, 2 Suppl 1, S7. https://doi.org/10.1186/1475-2883-2-S1-S7
- Udwadia, F.E. (1975). Chapter III: Tropical Eosinophilia. In Pulmonary Eosinophilia, 7, 35–155. Karger Publishers.
- WEBB, J.K., JOB, C.K. and GAULT, E.W. (1960). Tropical eosinophilia: demonstration of microfilariae in lung, liver, and lymphnodes. *Lancet (London, England)*, 1(7129), 835–842. https://doi.org/10.1016/s0140-6736(60)90730-3
- Weekly epidemiological record Relevé épidémiologique hebdomadaire. (2021). 2011(41), 497–508.
- Weil, G.J., Jain, D.C., Santhanam, S., Malhotra, A., Kumar, H., Sethumadhavan, K.V.P., Liftis. F. and Ghosh, T.K. (1987). A Monoclonal Antibody-Based Enzyme Immunoassay for Detecting Parasite Antigenemia in Bancroftian Filariasis. *The Journal of Infectious Diseases*, 156(2), 350–355. Retrieved from http:// www.jstor.org/stable/30136164
- Weil, G.J., Lammie, P.J. and Weiss, N. (1997). The ICT filariasis test: A rapid-format antigen test for diagnosis of bancroftian filariasis. *Parasitology Today*, 13(10), 401–404. https://doi.org/10.1016/S0169-4758(97)01130-7.
- Williams, S.A., DeSimone, S.M. and McReynolds, L.A. (1988). Species-specific oligonucleotide probes for the identification of human filarial parasites. *Molecular and Biochemical Parasitology*, 28(2), 163–169. https:// /doi.org/10.1016/0166-6851(88)90064-3
- Won, K.Y., Sambou, S., Barry, A., Robinson, K., Jaye, M., Sanneh, B., Sanyang, A., Gass, K., Lammie, P. J. and Rebollo, M. (2018). Use of antibody tools to provide serologic evidence of elimination of lymphatic filariasis in the Gambia. *American Journal of Tropical Medicine and Hygiene*, 98(1), 15–20. https://doi.org/ 10.4269/ajtmh.17-0371

World Health Organization. (2020). Weekly Epidemiological Record, 23 October 2020. 95(43), 509–524.

- Ximenes, C., Brandão, E., Oliveira, P., Rocha, A., Rego, T., Medeiros, R., Aguiar-Santos, A., Ferraz, J., Reis, C., Araujo, P., Carvalho, L. and Melo, F. L. (2014). Detection of Wuchereria bancrofti DNA in paired serum and urine samples using polymerase chain reaction-based systems. *Memorias Do Instituto Oswaldo Cruz*, 109(8), 978–983. https://doi.org/10.1590/0074-0276140155
- Yuvaraj, J., Pani, S.P., Vanamail, P., Ramaiah, K.D. and Das, P.K. (2008). Impact of seven rounds of mass administration of diethylcarbamazine and ivermectin on prevalence of chronic lymphatic filariasis in south India. *Tropical Medicine and International Health*, 13(5), 737–742. https://doi.org/10.1111/j.1365-3156.2008.02044.x
- Zhong, M., McCarthy, J., Bierwert, L., Lizotte-Waniewski, M., Chanteau, S., Nutman, T.B., Ottesen, E.A. and Williams, S.A. (1996). A polymerase chain reaction assay for detection of the parasite Wuchereria bancrofti in human blood samples. *The American Journal of Tropical Medicine and Hygiene*, 54(4), 357–363. https://doi.org/10.4269/ajtmh.1996.54.357

Cite this article as: Samiur Rahim and Muhammad Manjurul Karim (2022). Lymphatic Filariasis: A systematic review on its morbidity and road to elimination. *African Journal of Biological Sciences.* 4(4), 116-126. doi: 10.33472/AFJBS.4.4.2022.116-126.